# CASE REPORT Open Access



# Chronic unilateral groin pain in a young patient who injects drugs: a case report of needle fragment retentions

Heidi Laukkala<sup>1†</sup>, Otso Arponen<sup>2,3†</sup>, Mika O Murto<sup>4</sup> and Olli PO Nevalainen<sup>1\*</sup>

#### **Abstract**

**Background:** Subcutaneously retained needle fragments in people who inject drugs (PWIDs) are a possible cause of local symptoms, most commonly pain and infections. It remains unknown how common retained needle fragments are among PWIDs.

**Case presentation:** A young PWID consulted a primary care physician due to chronic left-sided groin pain. The patient suspected retention of a broken needle as the cause. She had used a re-used needle 3 months earlier. A plain pelvic radiograph confirmed a needle fragment in the patient's left groin, and a computed tomography scan located it adjacent to the femoral artery and vein. Another asymptomatic needle fragment was found in the right groin.

**Conclusion:** Needle fragments are possible causes of local symptoms among PWIDs. The clinical examination presents a potential risk of needlestick injury to the examiner, especially because patients may not be aware of all needle fragments as some are asymptomatic.

Keywords: People who inject drugs, Needle, PWID, Pain, Asymptomatic

# **Background**

The prevalence of needle fragment retention in people who inject drugs (PWIDs) is unknown as there are no studies of representative populations described in the literature. In 2002, Norfolk and Gray stated that 14 of 70 (20%) PWIDs held in Bristol police custody reported a total of 23 broken needles during their injecting history and noted that the majority (61%) of the broken needles had been re-used [1].

Subcutaneous needle retention in PWIDs commonly causes local symptoms such as pain and infections. Additionally, previous case reports have described serious complications from broken needles, including needle

<sup>†</sup>Heidi Laukkala and Otso Arponen contributed equally to this work

\*Correspondence: olli.nevalainen@tampere.fi

<sup>1</sup> Hatanpää Health Center, Tampere, Finland Full list of author information is available at the end of the article embolisms in the brain, heart, or lungs [2–6]. None-theless, the benefit of removing a needle fragment that causes local symptoms must be balanced against possible harms (such as operation-related risks, possible complications, and the risk posed to the surgical staff if the patient is infected with human immunodeficiency virus or viral hepatitis). As far as we know, there are no reports on simultaneous symptomatic and asymptomatic bilateral needle fragments in the same patient.

# **Case presentation**

A young female with a history of polysubstance use and an untreated hepatitis C infection visited a primary care physician due to left groin pain. The patient herself suggested that the pain could be caused by a broken needle that had remained embedded underneath the skin. She recalled that around 3 months before the consultation, she was desperate to find a suitable vein for drug injection. During the consultation, she demonstrated with a



© The Author(s) 2022. **Open Access** This article is licensed under a Creative Commons Attribution 4.0 International License, which permits use, sharing, adaptation, distribution and reproduction in any medium or format, as long as you give appropriate credit to the original author(s) and the source, provide a link to the Creative Commons licence, and indicate if changes were made. The images or other third party material in this article are included in the article's Creative Commons licence, unless indicated otherwise in a credit line to the material. If material is not included in the article's Creative Commons licence and your intended use is not permitted by statutory regulation or exceeds the permitted use, you will need to obtain permission directly from the copyright holder. To view a copy of this licence, visit http://creativecommons.org/licenses/by/4.0/. The Creative Commons Public Domain Dedication waiver (http://creativecommons.org/loublicdomain/zero/1.0/) applies to the data made available in this article, unless otherwise stated in a credit line to the data

violent hand movement how she virtually stabbed herself in the groin with the needle.

Because of a known hepatitis C infection and the possibility of a needle fragment, the physician did not use gloved fingers to palpate the area but rather employed forceps to identify possible metal beneath the skin. The skin in the groin area had tiny scars from frequent drug injections. Otherwise, inspection and clinical examination revealed nothing remarkable. A pelvic radiograph was requested and revealed needle fragments in the left and right sides of her groin (Fig. 1A). The patient was unaware of the asymptomatic needle in the right groin. A radiologist attempted to identify the exact location of the needle fragments using ultrasound, but these could not be visualized. The patient was referred to a tertiary care hospital for surgical assessment. The surgeon prescribed a computed tomography scan (Fig. 1B and C) after verifying that the patient's human chorionic gonadotropin level was normal to rule out possible pregnancy. She was then referred to surgery for the removal of the needle fragments. The patient did not come to the surgical clinic at the appointed time, likely reflecting her unstable living situation with continuing drug use; this could also explain why she consulted a physician for the first time only months after the needle fragmentation incident. Attempts are being made to engage the patient in substance use disorder treatment. Furthermore, the patient has been made aware of the city's and several non-profit organizations' free syringe services programs for PWIDs.

### **Discussion and conclusions**

Repeated injection of drugs damages veins, leading to vein sclerosis [7]. Consequently, due to damaged and inaccessible peripheral veins, some PWIDs turn to central veins such as those of the groin and neck, and they sometimes even inject subcutaneous or muscle tissues [7]. Indeed, patients with needle retentions near central veins are likely to have a prolonged drug use history. When a PWID presents with local pain (or inflammation) in an injection area, clinicians should ask about the possibility of fragmented needles. To avoid a needlestick injury, clinicians should be aware that retained needles can be asymptomatic. In addition, a needle fragment can be a subtle incidental finding in imaging examinations and thus can be easily overlooked if the examiner is unaware of the patient's background. It is therefore important that the individual's intravenous drug use is disclosed when referring the patient for radiological examinations. Depending on the orientation and depth of the needle in the tissue, needle fragments may not always be identified using ultrasound, as this case demonstrated.

We did not ask the patient why she sought medical attention only 3 months after the suspected fragmentation of a needle. In general, PWIDs may have severely delayed presentation to health care for medical problems because of previous negative experiences with stigma and withdrawal. Furthermore, PWIDs are at a higher risk of treatment failures [7]. Although Finland has several low-threshold outpatient health services for PWIDs, including health centers that the patient can

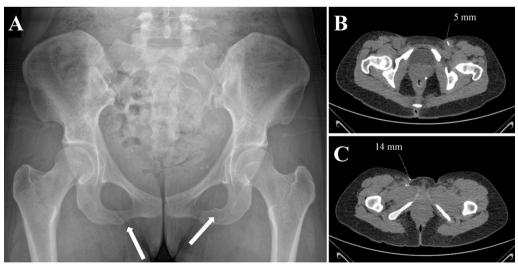

**Fig. 1** A young female patient who injects drugs with two broken needle fragments roughly 10 mm long. The fragments were visible on a plain radiograph (**A**). The fragments could not be visualized in the ultrasound assessment. The patient underwent subsequent computed tomography imaging to precisely locate the fragments. The fragment on the left side was close (5 mm) to the skin and adjacent to the femoral artery and veins (**B**). The tip of the fragment on the right side was located 14 mm from the skin; however, it did not pose a threat to either arterial or venous structures

contact for immediate on-call consultation, some PWIDs may choose not to contact health care providers. In our municipality, opioid use disorder treatment involves both administration of medication as well as organization of social support, contact with the unemployment office, and a clinical follow-up. After recovery has started, patients are referred to the local primary care health center for follow-ups. At present, there are no supervised injection facilities in use in Finland. Supervised injection facilities could constitute places to reach marginalized and homeless PWIDs, provide information on outpatient services, teach safer injection techniques, and exchange needles. There is growing evidence that these facilities reduce injection complications [8, 9]. Furthermore, medical staff could teach or help to organize information sessions on performing injections safely for PWIDs to reduce injection complications.

Once a fragmented needle is detected, the benefit of its removal must be balanced against the risks (including the risk posed to the operator). We empirically suggest that, in addition to managing the fragmented needle, clinicians should educate PWIDs of the services available to them as well as encourage PWIDs to use new needles and to seek medical help when needed.

#### Abbreviation

PWID: Person who injects drugs; PWIDs: People who inject drugs.

#### Acknowledgements

Not applicable.

# **Author contributions**

All the authors equally contributed to conceptualization, data curation, formal analysis, investigation, methodology, project administration, visualization, and writing the manuscript. All authors read and approved the final manuscript.

#### Funding

None of the authors received funding to report the case.

#### Availability of data and materials

All relevant data is presented within the manuscript.

# **Declarations**

# Ethics approval and consent to participate

The patient provided written informed consent to report her case. We received our institution's permission (Permission Identification: R21662) to compile this work.

#### Consent for publication

The patient provided her written informed consent to publish her case. We received our institution's permission (Permission Identification: R21662) to compile this work.

# **Competing interests**

Doctors Heidi Laukkala, Otso Arponen, Mika Murto, and Olli Nevalainen declare that they have no affiliations with or involvement in any organization or entity with any financial or non-financial interest in the subject matter or materials discussed in this manuscript.

#### **Author details**

<sup>1</sup>Hatanpää Health Center, Tampere, Finland. <sup>2</sup>Department of Radiology, Tampere University Hospital, Tampere, Finland. <sup>3</sup>Faculty of Medicine and Health Technology, Tampere University, Tampere, Finland. <sup>4</sup>Department of Surgery, Tampere University Hospital, Tampere, Finland.

Received: 24 September 2021 Accepted: 21 April 2022 Published online: 13 May 2022

#### References

- Norfolk GA, Gray SF. Intravenous drug users and broken needles-a hidden risk? Addiction. 2003;98:1163-6.
- Nérot A, Bing F. Acute stroke secondary to intracranial arterial needle migration. Neurology. 2020;94:841–2.
- Waidyanatha S, Sekhsaria S. Left ventricular perforation from a dislodged needle migrating via a pulmonary artery branch in an intravenous drug user. BMJ Case Rep. 2021;14:e237333.
- Scheggi V, Mariani T, Mazzoni C, Stefàno PL. A case of needle embolism in a drug abuser, a diagnostic and therapeutic challenge. Cardiothorac Surg. 2020:28:26.
- Arafat AA, Rady M, Ebrahim M, Elmahrouk AF. Needle pulmonary embolism in an intravenous drug user: a case report. Int J Ment Heal Addict. 2020. https://doi.org/10.1007/s11469-020-00420-y.
- Angelos MG, Sheets CA, Zych PR. Needle emboli to lung following intravenous drug abuse. J Emerg Med. 1986;4:391–6.
- Ciccarone D, Harris M. Fire in the vein: heroin acidity and its proximal effect on users' health. Int J Drug Policy. 2015;26(11):1103–10. https://doi. org/10.1016/j.drugpo.2015.04.009 (Epub 2015 Apr 17).
- 8. Levengood TW, Yoon GH, Davoust MJ, Ogden SN, Marshall BDL, Cahill SR, Bazzi AR. Supervised injection facilities as harm reduction: a systematic review. Am J Prev Med. 2021;61(5):738–49.
- European Monitoring Centre for Drugs and Drug Addiction. Health and social responses to drug problems: an European guide. 2017. https:// www.emcdda.europa.eu/publications/manuals/health-and-social-responses-to-drug-problems-a-european-guide en. Accessed 24 Feb 2022.

### **Publisher's Note**

Springer Nature remains neutral with regard to jurisdictional claims in published maps and institutional affiliations.

# Ready to submit your research? Choose BMC and benefit from:

- fast, convenient online submission
- $\bullet\;$  thorough peer review by experienced researchers in your field
- rapid publication on acceptance
- support for research data, including large and complex data types
- gold Open Access which fosters wider collaboration and increased citations
- maximum visibility for your research: over 100M website views per year

#### At BMC, research is always in progress.

Learn more biomedcentral.com/submissions

